



Bamboo housing for poultry at field conditions



Traditional brooding of chicks in a cardboard box

Bamboo feeders used to feed poultry



Vanaraja male and female birds

Source : ICAR Mizoram Centre



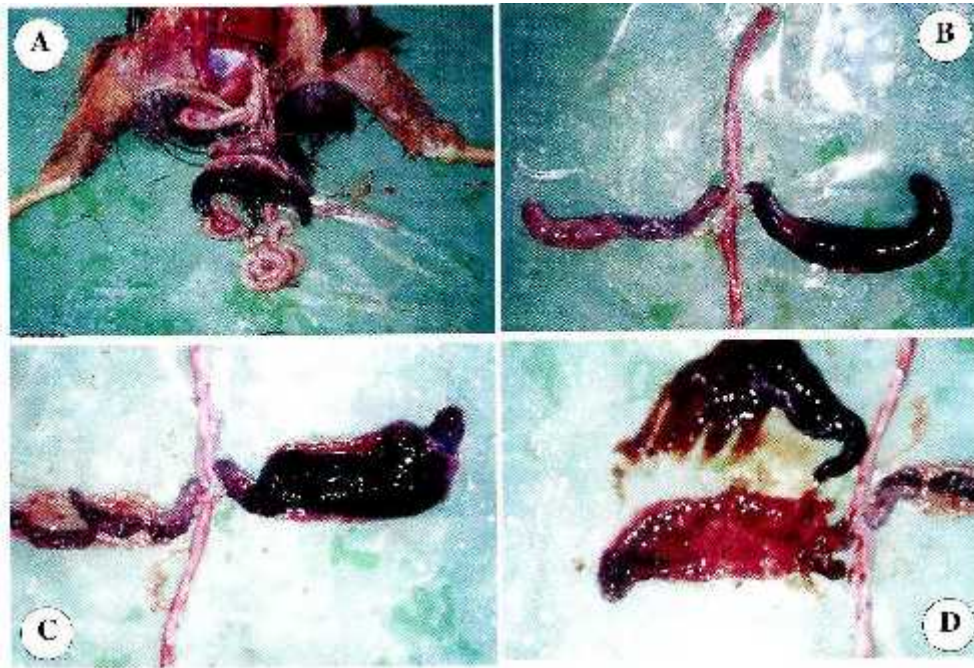

Typical Postmortem lesions in coccidiosis



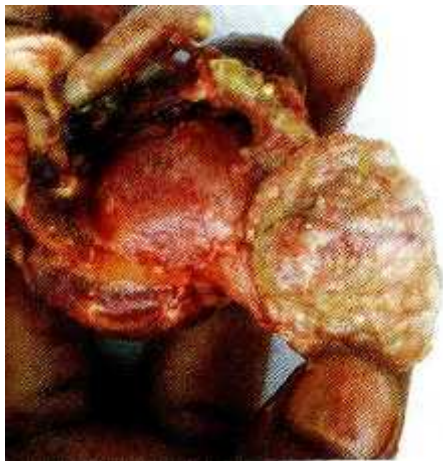

Hemorrhages on tip of proventricular papillae in ND affected bird



A mizo woman feeding the birds in backyard



Small scale intensive poultry rearing